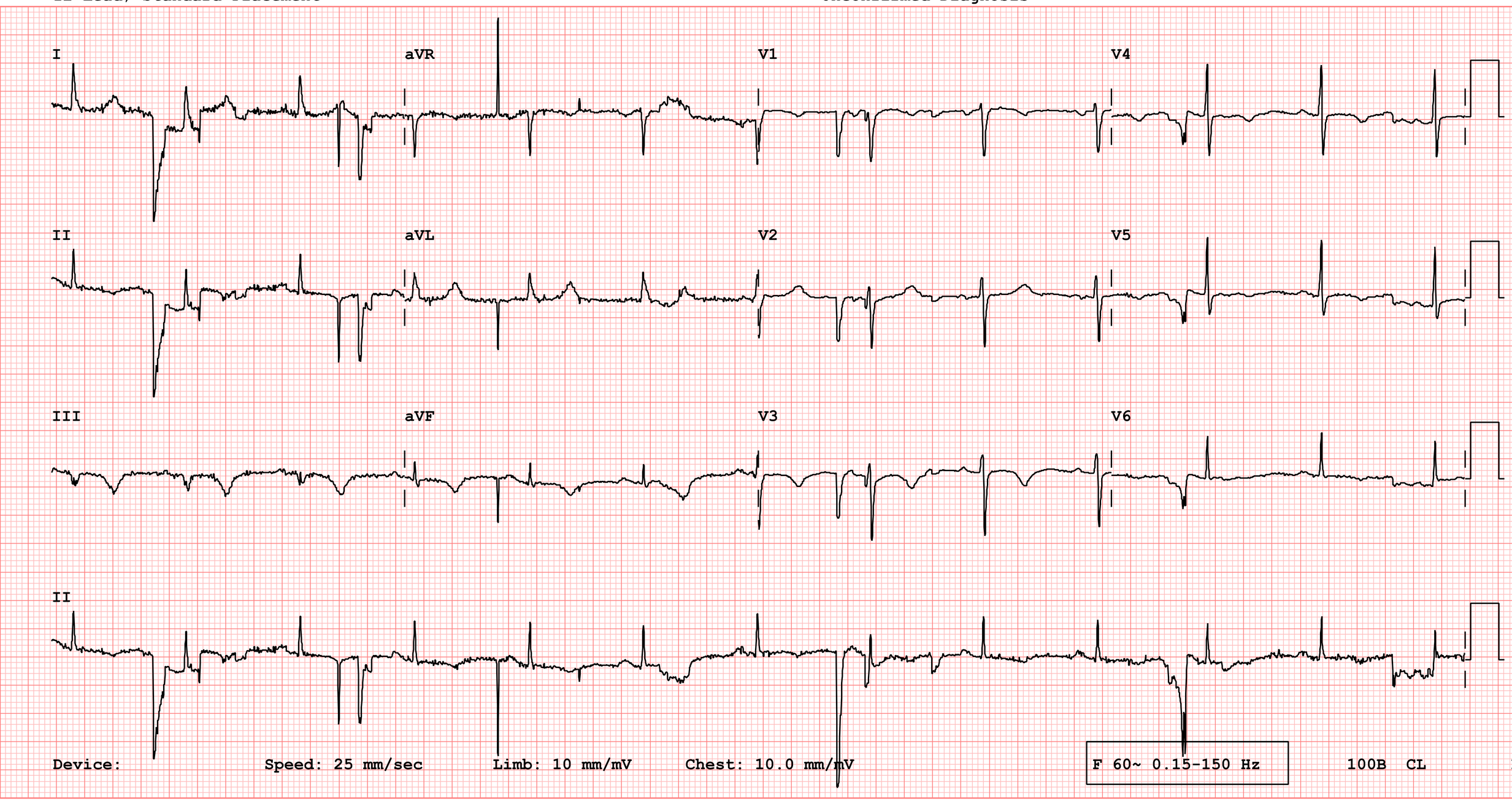
BAHETI KAMALABAI 29/09/2021 17:50:52

83 Years Female SRINIVASA HEART CENTRE,HNK,WGL.

Rate	122	. ECTOPIC ATRIAL TACHYCARDIA, UNIFOCAL	abnormal P axis, V-rate> 99
RR	492	. MULTIFORM VENTRICULAR PREMATURE COMPLEXES	short R-R, variable morphology
PR	174	. ABNORMAL T, PROBABLE ISCHEMIA, WIDESPREAD	T <-0.50mV, ant/lat/inf
QRSD	85	. PROLONGED QT INTERVAL	QTc >500mS
QT	413		
QTcB	589		
QTcF	523		
--AXIS--			
P	176		
QRS	6		
T	-45		

- ABNORMAL ECG -

12 Lead; Standard Placement Unconfirmed Diagnosis



Device: Speed: 25 mm/sec Limb: 10 mm/mV Chest: 10.0 mm/mV F 60~ 0.15-150 Hz 100B CL P?